MP Debray

Femme, 49 ans

Dyspnée d'aggravation progressive







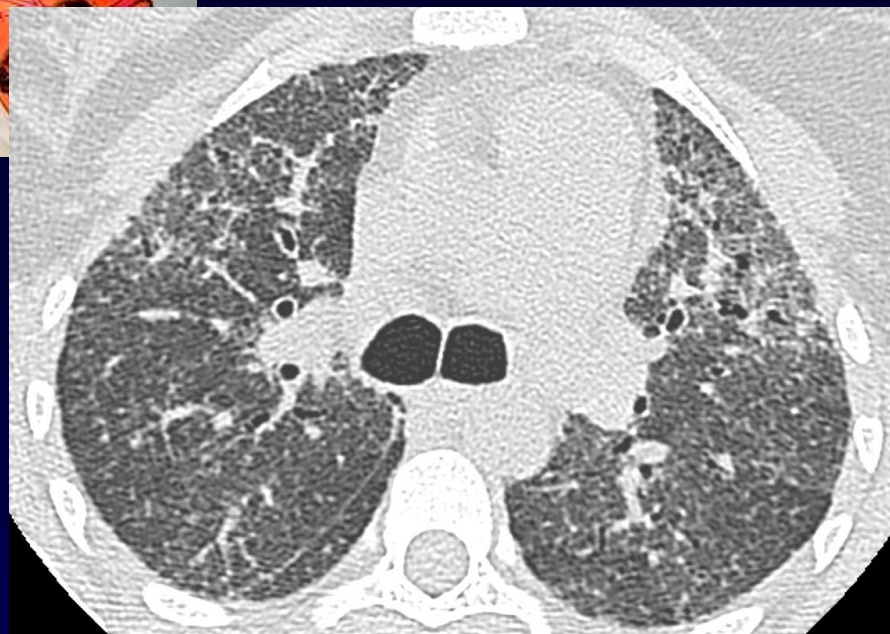

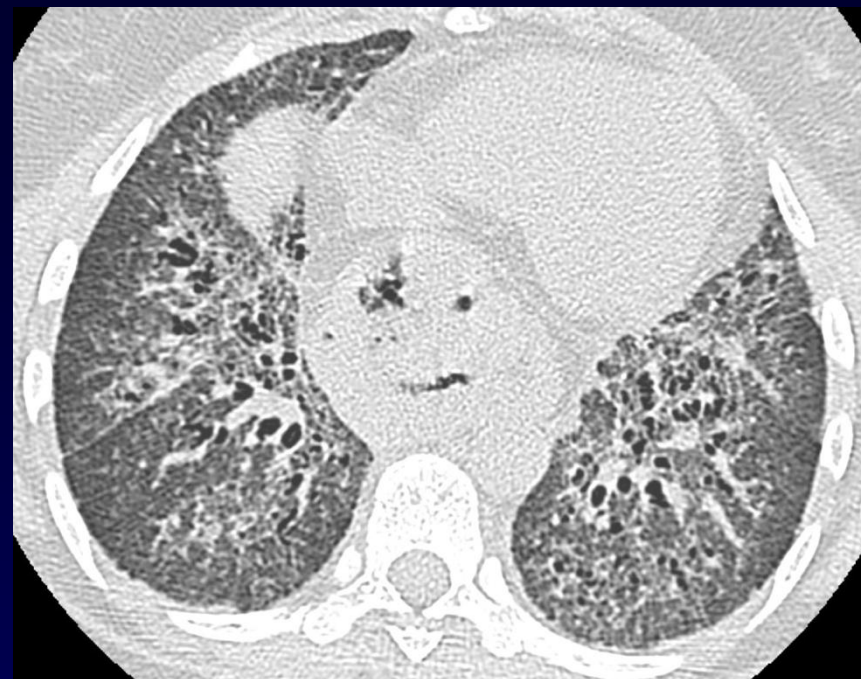

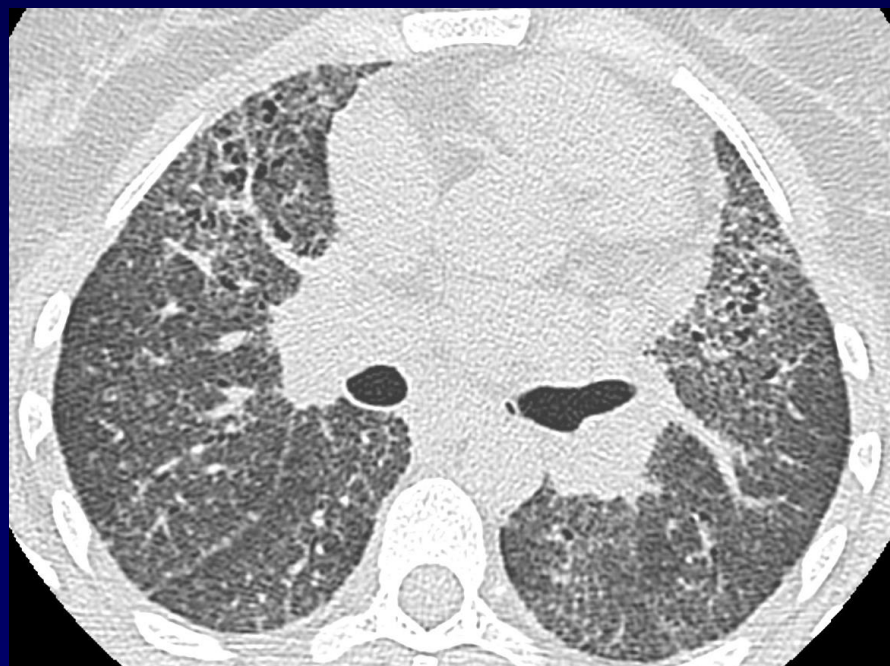

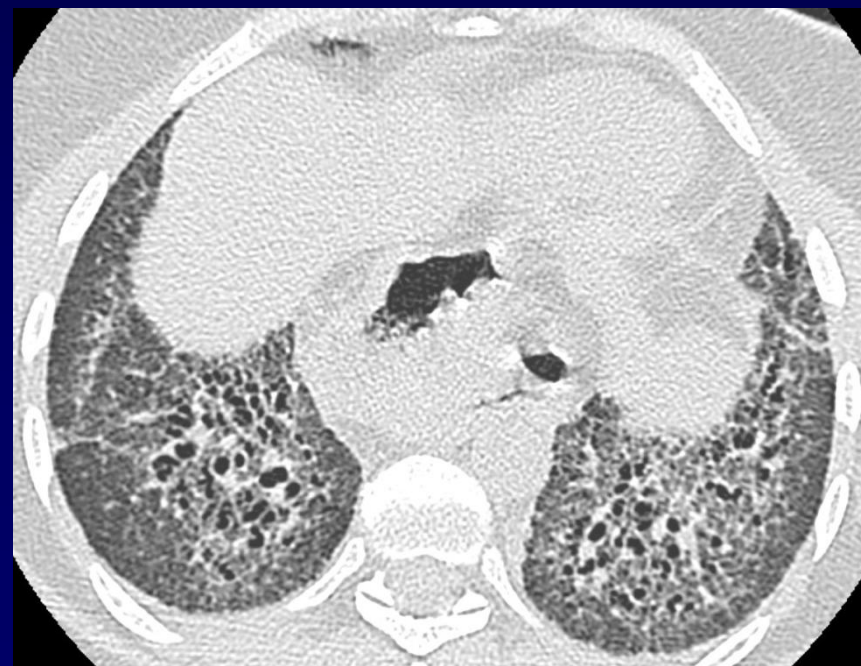

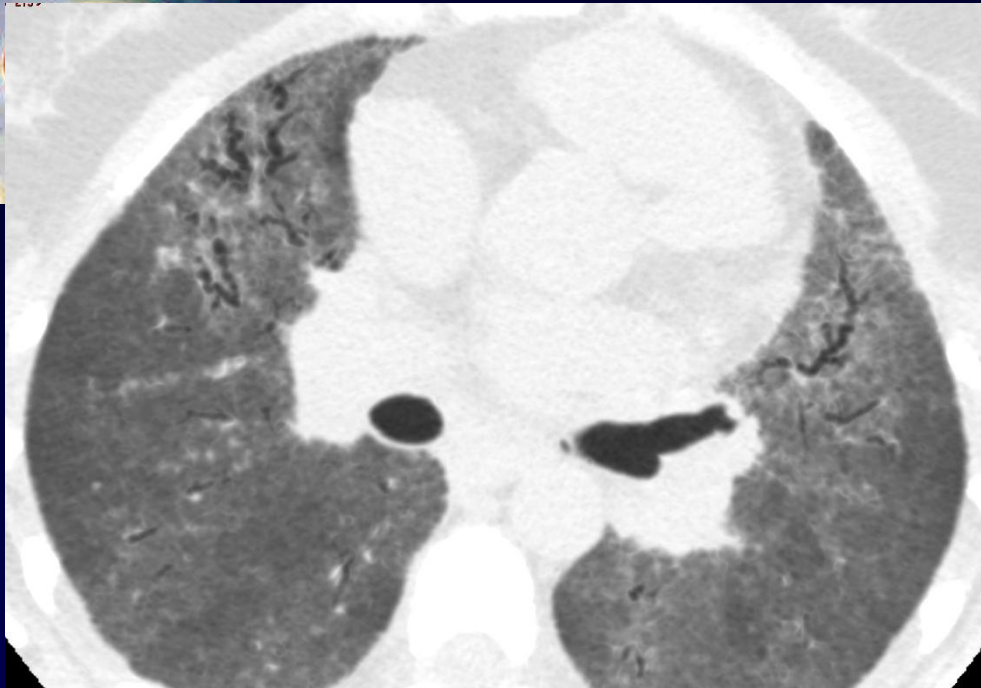

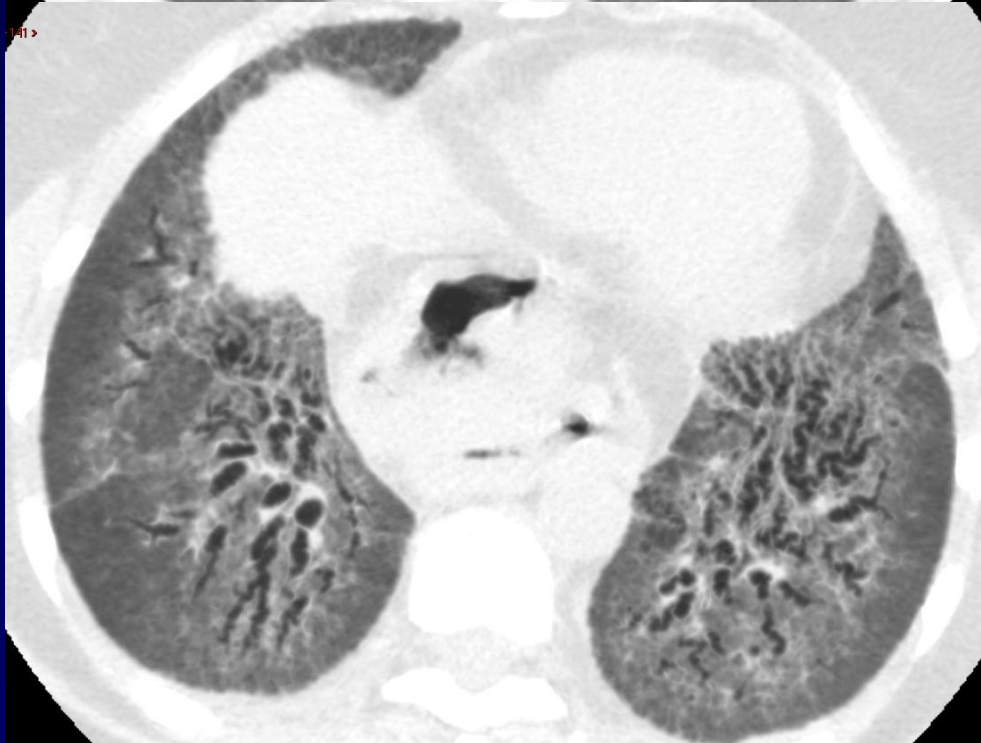

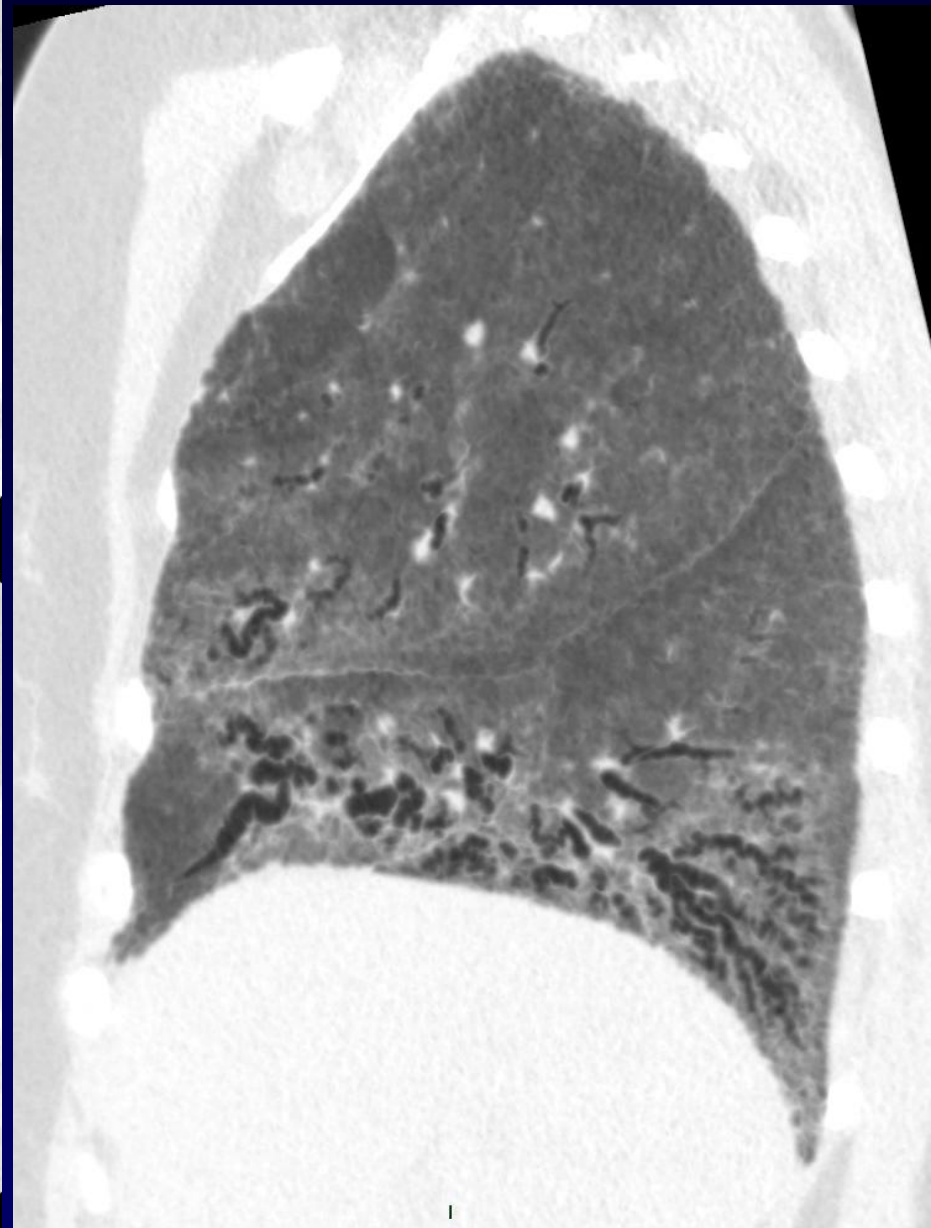

Diagnostic ?



Diagnostic

Pneumopathie interstitielle fibrosante

Aspect TDM évocateur de PINS fibrosante
(pneumopathie interstitielle non spécifique)

Auto-immunité Ac anti PM-Scl



Evolution

EFR syndrome restrictif sévère

Oxygénodépendance

Traitement corticoïde et immunosuppresseur

Bilan pré-greffe pulmonaire